

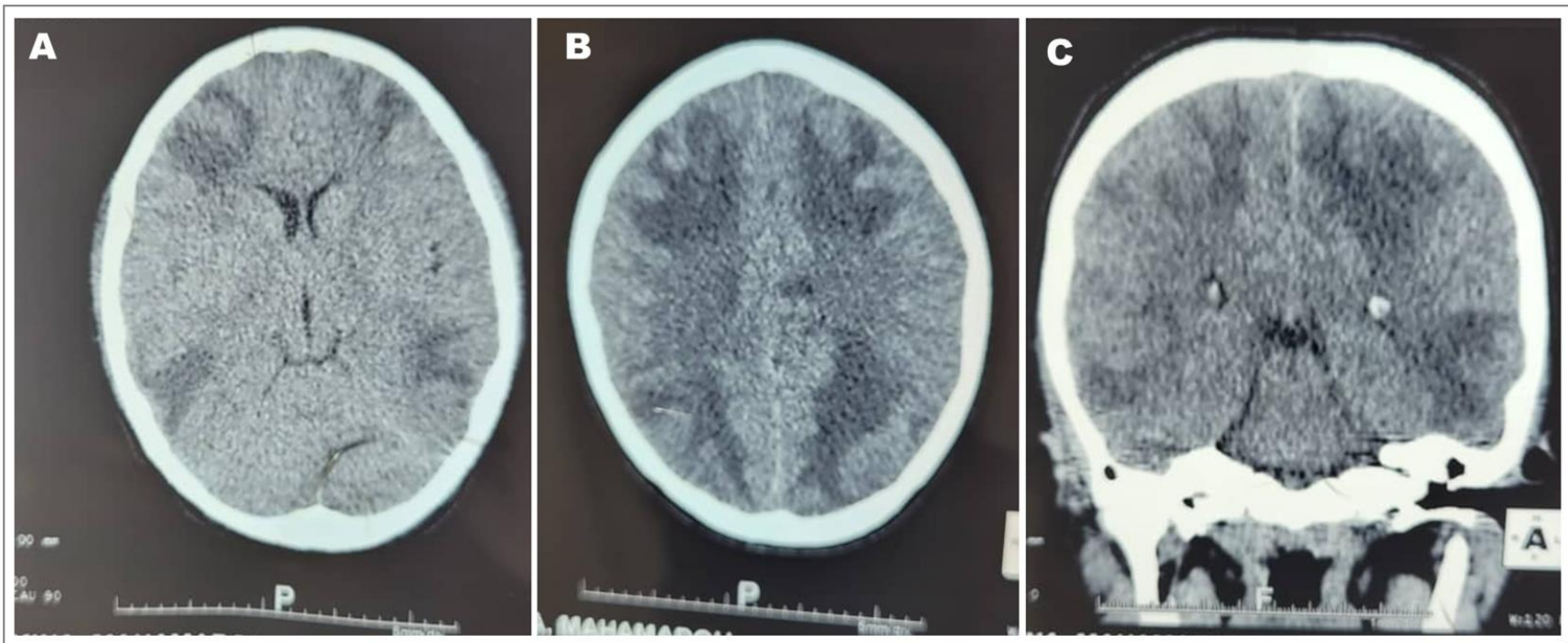


Figure S1. The brain computed tomography (CT) scan without contrast showing bright cortical sulci with asymmetric white matter lesions visible as areas of low attenuation. A and B. CT axial image of the brain showing the lateral ventricles (A); C. CT coronal image.